



Brazilian Journal of OTORHINOLARYNGOLOGY

www.bjorl.org



ORIGINAL ARTICLE

Sinonasal organising haematoma – a little known entity[☆]



Lalee Varghese  ^{a,*}, Sramana Mukhopadhyay  ^b, Raghav Mehan  ^a,
Regi Kurien  ^a, Meera Thomas  ^b, Rupa Vedantam  ^a

^a Christian Medical College, Department of Otorhinolaryngology, Vellore, India

^b Christian Medical College, Department of Pathology, Vellore, India

Received 20 February 2018; accepted 29 May 2018

Available online 17 July 2018

KEYWORDS

Haematoma;
Paranasal sinuses;
Unilateral;
Neoplasms;
Benign;
Epistaxis;
Surgery

Abstract

Introduction: Sinonasal organising haematoma is a recently described, rare, benign inflammatory condition, which closely resembles malignancy in its clinical presentation.

Objective: To describe the clinical features of organising haematoma and to review the evolution of surgical options successfully used.

Methods: A retrospective review of charts of all patients with a histopathological diagnosis of sinonasal organising haematoma was performed.

Results: Six (60%) of the 10 patients were male with a mean age of 47.4 years. All patients had unilateral disease with recurrent epistaxis as the presenting symptom. Maxillary sinus was the most commonly involved sinus. There was no history of trauma in any of the patients. Hypertension (80%) was the most commonly associated comorbidity. Contrast-enhanced CT scan of the paranasal sinuses showed heterogeneous sinus opacification with/without bone erosion. Histopathological examination was diagnostic. Complete endoscopic excision was done in all patients resulting in resolution of the disease.

Conclusion: Awareness of this relatively new clinical entity and its evaluation and treatment is important for otolaryngologists, maxillofacial surgeons and pathologists alike. Despite the clinical picture of malignancy, histopathological features of benign disease can safely dispel such a diagnosis.

© 2018 Associação Brasileira de Otorrinolaringologia e Cirurgia Cérvico-Facial. Published by Elsevier Editora Ltda. This is an open access article under the CC BY license (<http://creativecommons.org/licenses/by/4.0/>).

[☆] Please cite this article as: Varghese L, Mukhopadhyay S, Mehan R, Kurien R, Thomas M, Vedantam R. Sinonasal organising haematoma – a little known entity. Braz J Otorhinolaryngol. 2019;85:698–704.

* Corresponding author.

E-mail: laleevarghese@yahoo.co.in (L. Varghese).

Peer Review under the responsibility of Associação Brasileira de Otorrinolaringologia e Cirurgia Cérvico-Facial.

PALAVRAS-CHAVE

Hematoma;
Seios paranasais;
Unilateral;
Neoplasias;
Benigno;
Epistaxe;
Cirurgia

Hematoma nasossinusal em organização – uma entidade pouco conhecida**Resumo**

Introdução: Hematoma nasossinusal em organização é uma condição inflamatória benigna rara, recentemente descrita, que se assemelha a lesões malignas em sua apresentação clínica.

Objetivo: Descrever as características clínicas do hematoma em organização e analisar a evolução das opções cirúrgicas usadas com sucesso.

Método: Foi feita a revisão retrospectiva dos prontuários de todos os pacientes com diagnóstico histopatológico de hematoma nasossinusal em organização.

Resultados: Seis (60%) dos 10 pacientes eram do sexo masculino, com média de 47,4 anos. Todos os pacientes apresentavam doença unilateral com epistaxe recorrente como sintoma de apresentação. O seio maxilar era o mais comumente afetado. Não havia histórico de trauma em qualquer dos pacientes. Hipertensão (80%) foi a comorbidade mais comumente associada. A tomografia computadorizada dos seios paranasais com contraste mostrou opacificação heterogênea do seio com/sem erosão óssea. O exame histopatológico foi diagnóstico. A excisão endoscópica completa foi feita em todos os pacientes, resultou na resolução da doença.

Conclusão: A conscientização a respeito dessa entidade clínica relativamente nova e sua avaliação e tratamento são importantes para os otorrinolaringologistas, cirurgiões buco-maxilo-faciais e patologistas. Apesar do quadro clínico de malignidade, as características histopatológicas da doença benigna podem descartar com segurança esse diagnóstico.

© 2018 Associação Brasileira de Otorrinolaringologia e Cirurgia Cérvico-Facial. Publicado por Elsevier Editora Ltda. Este é um artigo Open Access sob uma licença CC BY (<http://creativecommons.org/licenses/by/4.0/>).

Introduction

Sinonasal organising haematoma (OH) is an uncommon, non-neoplastic condition, which is locally aggressive. It was first reported in Japanese literature in 1917 by Tadokoro as a “blood boil of the maxillary sinus”.¹ It has also been referred to as haematoma,² haematoma-like mass,¹ pseudotumour³ or organising haematoma of the maxillary sinus.⁴ The maxillary sinus is known to be the most commonly involved sinus.^{5,6} The aetiopathogenesis of this entity is still ambiguous.

The disease is mostly unilateral and usually presents with nasal obstruction and epistaxis.^{4,5} Contrast-enhanced CT scan of the paranasal sinuses may reveal bony destruction, erosions and heterogeneous soft tissue densities in the involved sinuses. The close resemblance of these radiological findings to a maxillary sinus malignancy creates a diagnostic dilemma. Multiple biopsies are often performed because they often result in a “negative biopsy”. Complete surgical excision either by an endoscopic or a combined sublabial and endoscopic approach is the definitive treatment for OH. Total excision also enables the pathologist to systematically exclude other pathological diagnoses which may present in a similar manner.

Awareness regarding OH is still very low, both among the clinicians as well as the pathologists. In the present report, we aimed to study the clinical profile, management and treatment outcomes of all patients diagnosed with sinonasal OH seen over the last 6 years.

Methods

We conducted a retrospective chart review of patients who were diagnosed with OH between 2010 and 2016 at a tertiary

care hospital in South India. Data regarding demography, clinical features, radiology, histopathology, treatment and follow up was collected and analysed. The study was approved by the Institutional Review Board.

Results**Demography**

A total of 10 patients were diagnosed with OH during the study period. Most (60%) patients were males. The mean age at presentation was 47.4 ± 12.3 years (range 28–63 years). All patients had unilateral disease. There was no side predilection, pathology being present on the right side in five patients and on the left side in another five patients. The duration of symptoms ranged from 2 months to 12 years (mean = 28.4 months) (Table 1).

Clinical features

Most (80%) patients had ipsilateral nasal obstruction. There was a history of recurrent epistaxis in all patients, with only one patient having blood-stained nasal discharge and the rest having moderate epistaxis. One patient complained of periorbital swelling and epiphora of recent onset. Headache, facial pain, cheek swelling and numbness were the other symptoms that patients complained of.

Hypertension was the most common (80%) comorbidity. One patient suffered from mild factor XI deficiency which was indicated by a deranged activated partial thromboplastin time (APTT). This patient also had hypertension. One patient had associated idiopathic thrombocytopenia, which

Table 1 Demographics and clinical profile of the study patients (n = 10).

Case no.	Age (years)/Sex	Side	Symptoms	Duration of symptoms (months)	Nasal endoscopy findings	Comorbidities
1	54/M	R	Nasal obstruction, epistaxis	12	Bulging of lateral wall, Mass in MM	HTN, Factor XI deficiency
2	32/M	R	Nasal obstruction, epistaxis, headache, periorbital swelling, epiphora	144	Mass filling nasal cavity	Nil
3	57/F	R	Nasal obstruction, epistaxis, facial pain	6	Bulging of lateral wall	HTN
4	28/M	L	Nasal obstruction, epistaxis	48	Blood stained discharge in MM	Nil
5	63/M	L	Nasal obstruction, blood stained discharge, cheek swelling	12	Bulging of lateral wall	HTN
6	52/M	L	Epistaxis	2	Blood clot in MM	HTN Thrombocytopenia
7	55/M	L	Nasal obstruction, epistaxis, nasal mass	24	Black fleshy friable mass	HTN
8	57/F	R	Epistaxis	18	Fleshy mass	HTN, DM
9	42/F	R	Nasal obstruction, epistaxis, headache, cheek numbness	6	Fleshy polypoidal gritty mass	HTN, DM
10	34/F	L	Nasal obstruction, epistaxis, headache	12	Fleshy vascular mass	HTN

M, Male; F, Female; R, Right; L, Left; MM, Middle Meatus; HTN, Hypertension, DM, Diabetes mellitus.

was corrected before the surgical intervention. None of the patients were taking anticoagulant drugs. Three patients had undergone endoscopic sinus surgery at another centre before presentation, but two patients had no biopsy report. In the third patient the report was of a benign polyp.

Preoperative rigid nasal endoscopy revealed a vascular nasal mass in six patients (60%) and bulging of the lateral nasal wall in three patients (30%). Two patients did not have any of the above features, but showed blood stained discharge or blood clot in the middle meatus. Biopsy was done before the definitive surgical excision in seven (70%) patients, none of which was suggestive of malignancy. In four patients pre-operative histopathological examination was suggestive of OH whereas in the other three it was reported as fibrinous exudate and no viable tissue.

Radiology

Contrast-enhanced CT scan of the paranasal sinuses was obtained for each patient before surgery. Mild to moderately enhancing, heterogeneous, soft tissue opacification filling the sinuses was observed in all the scans (Fig. 1a). In addition, 80% scans showed multiple intralesional areas of calcification. Table 2 depicts the various sites of involvement.

The maxillary sinus was involved in all cases with a unilateral soft tissue density mass causing expansion of the sinus, cortical thinning, bone remodelling and widening of the infundibulum in all patients (Fig. 1a). In four patients

(40%), extension of the mass into the anterior and posterior ethmoid sinuses was noted. The frontal sinus was involved in two patients and the sphenoid sinus in one patient. Bony erosions of the sinus walls were evident in three patients (30%). In one patient (Case 5), there was extensive bony destruction (Fig. 1b). The mass (6.2 × 4.5 × 5.6 cm in size) was seen eroding all walls of the left maxillary sinus, lamina papyracea, orbital floor and hard palate. The lesion was extending into the pterygopalatine and infratemporal fossae eroding the lateral pterygoid plate, superiorly extending into the orbit abutting the inferior rectus and inferior oblique muscles and anteriorly extending into the premaxillary region and subcutaneous plane.

Treatment and intraoperative findings

All 10 patients underwent complete excision of the lesion under general anaesthesia. Eight patients underwent endoscopic excision alone while two patients underwent excision via a combined endoscopic and sublabial approach (Table 3). Inferior turbinectomy was combined with excision of the mass in four patients to provide adequate airway, as the inferior turbinate was floppy and medialised due to mass effect. In most patients (80%), the sinonasal mass was friable and necrotic and interspersed with blood clots. There was a polypoidal mass in one patient and a cystic mass with blood clots in another patient. The lesion did not involve or infiltrate the sinonasal mucosa in any patient and could be easily

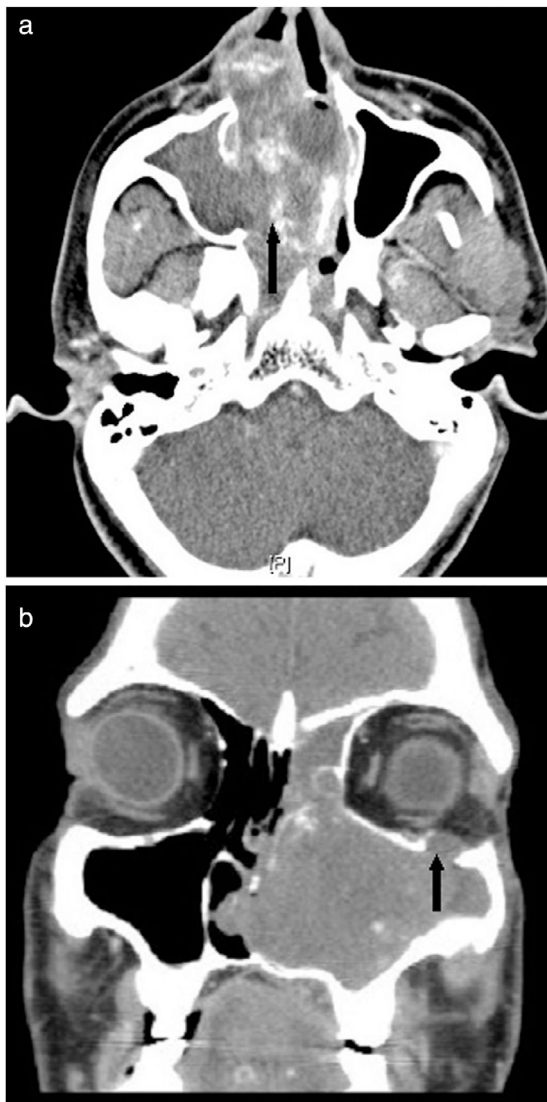

Figure 1 (a) Contrast-enhanced CT scan of the paranasal sinuses axial view showing heterogeneous, soft tissue opacification (black arrow) filling the right maxillary sinus and right nasal cavity pushing the septum to the left. (b) CT scan of the paranasal sinuses coronal view showing expansion of the left maxillary sinus cavity, bone remodelling, widening of the infundibulum and erosion of the orbital floor (black arrow).

separated from it. The sinonasal mucosa appeared mildly oedematous and was sent separately for histopathology.

Histopathology

Histopathological examination of the specimens showed a polypoidal mass with overlying mucosal ulceration and acute inflammatory exudates. Viable respiratory mucosa usually showed squamous metaplasia in foci (Fig. 2a). The histopathological findings in the subepithelial stroma were a combination of haemorrhage, oedema, infarction, fibrin exudate, stromal hyalinisation and vascular proliferation with ectatic vascular channels and organising thrombi (Fig. 2b–d). Old haemorrhage with haemosiderin deposits and focal dystrophic calcification were seen in a few

cases. Many had associated inflammatory granulation tissue with moderate-to-dense mixed inflammatory infiltrates. Occasional multinucleate giant cells and cholesterol clefts were also noted in a case each. Although surface bacterial colonisation was seen, fungal organisms were not demonstrated. There was no cellular atypia. Associated inflammatory polyps and features of mild-to-moderate chronic sinusitis were seen in most of the patients (70%).

Follow up

The immediate postoperative period was uneventful in all the patients. None of the patients had excessive haemorrhage in the perioperative period or required blood transfusion. All patients were asymptomatic at six months and five patients who underwent postoperative rigid nasal endoscopy had well mucosalised maxillary sinuses with no evidence of residual disease.

Discussion

OH is a rare, benign condition with locally aggressive behaviour. The pathogenesis of the lesion is haemorrhage into a sinus (typically, the maxillary sinus) and formation of a chronic haematoma. This is followed by organisation through fibrosis and neovascularisation. Song et al.⁴ have described “organization” as “replacement of blood clots by fibrous tissue” and introduced the terminology “organising haematoma of the maxillary sinus”. The previously used terminologies were haematoma,² haematoma-like mass,¹ pseudotumour³ and organised haematoma. The cause for haemorrhage is often unclear. All except two of our patients were hypertensive and this could be a cause for the bleed. Two patients who were hypertensive had coagulation disorders, further increasing their risk for an intrasinus bleed. When bleeding occurs within the nasal cavity, the clots are easily expelled either by forceful blowing of the nose by the patient, manual removal or ciliary action along with mucus. In contrast, when bleeding occurs into a closed sinus, particularly if the blood clot is large, a chronic haematoma results. This haematoma then gets replaced by fibrous tissue and newly formed blood vessels, leading to the formation of OH.

Most reports suggest that the commonest paranasal sinus to be affected is the maxillary sinus.^{5,6} Obstruction of the sinus ostium leads to negative intraluminal pressure and decreased ventilation.⁷ In our study, the maxillary sinus was involved in all the patients. Additionally, in some patients the lesion extended beyond the confines of the maxillary sinus. Previously, only three cases (one involving frontal sinus and two involving sphenoid sinus -) of extra maxillary sinonasal OH have been reported.⁵ We report four new cases of extra-maxillary involvement of OH involving the anterior and posterior ethmoid sinuses ($n=4$), frontal ($n=2$) and sphenoid sinuses ($n=1$). The mean age of presentation in our series was 47.4 years with a male predominance, which is similar to that reported in other studies.^{4,5,7,8}

The aetiopathogenesis of OH is still not clearly understood. Accumulation of blood in the maxillary sinus is believed to be the trigger for OH. The cause of bleeding into the sinus may be trauma, surgery, bleeding diatheses or

Table 2 Radiological profile of the study patients (n = 10).

Case n	CT scan	Bone erosion	Intralesional hyperdensities
	sites involved		
1	MS + NC	No	No
2	MS + AE + PE + FS + NC + NPX	Yes (LP + hard palate)	Yes
3	MS + AE + PE + FS + SS + NC	Yes (orbital floor)	Yes
4	MS	No	Yes
5	MS + AE + PE + NC	Yes (LP + orbital floor + hard palate + anterior and posterior wall MS)	Yes
6	MS	No	Yes
7	MS + AE + PE + NC	No	Yes
8	MS	No	No
9	MS	No	Yes
10	MS + NC	No	Yes

NC, Nasal Cavity; MS, Maxillary Sinus; AE, Anterior Ethmoid sinuses; PE, Posterior Ethmoid sinuses; FS, Frontal Sinus; SS, Sphenoid Sinus; LP, Lamina Papyracea; NPX, Nasopharynx.

Table 3 Surgical profile and outcomes of the study patients (n = 10).

Case n	Treatment	Intraop findings	Follow up	
	Surgery		Symptoms at 6 months	Endoscopic finding
1	ESS + inferior turbinectomy	Friable mass filling MS	Nil	No disease
2	ESS	Polypoidal mass filling sinuses and nasal cavity	Nil	–
3	ESS + CL + inferior turbinectomy	Friable necrotic mass with blood clots	Nil	–
4	ESS	Friable necrotic mass filling MS	Nil	No disease
5	ESS + CL + inferior turbinectomy	Fleshy necrotic mass	Nil	–
6	ESS	Blood clot, cystic swelling with solid component	Nil	No disease
7	ESS + inferior turbinectomy	Black fleshy friable mass, septal perforation	Nil	No disease
8	ESS	Fleshy mass	Nil	No disease
9	ESS	Fleshy polypoidal gritty mass	Nil	–
10	ESS	Yellowish fleshy necrotic mass	Nil	–

ESS, endoscopic sinus surgery; CL, Caldwell Luc.

a haemorrhagic lesion within the sinus. Some authors have suggested that either a ruptured aneurysm of a medium-sized vessel related to the affected sinus or inflammatory erosion of an arterial wall may be causative as well.⁸ The aetiological factors related to this could be aggressive fungal infection, radiation therapy and recurrent epistaxis.^{7,9} In a study by Choi et al.,⁵ about 30% (6 out of 17 patients) of patients with OH were hypertensive and were on aspirin. The antiplatelet agent was proposed as a possible causative factor in these patients. In our study, 80% of the patients were hypertensive. Among those who had hypertension, one patient had factor XI deficiency and another had thrombocytopenia. The effect of these comorbidities could have been cumulative. None of the patients in our series were on any

antiplatelet medications. Three patients, however, gave history of recent nasal surgery and this could also have been a cause for haematoma formation. In view of the high prevalence of hypertension among our series of patients diagnosed with OH, we believe that hypertension itself may be a risk factor for developing OH.

A number of theories have been proposed to explain pathogenesis of this condition.^{7–10} The “negative spiral theory” proposed by Omura et al.¹⁰ is based on immunohistopathological evidence,¹¹ and is the most accepted theory at present. Collection of blood in the paranasal sinuses with poor sinus ventilation and drainage can lead to haematoma formation, which remains in the sinus for a long time. As part of the biological healing processes,

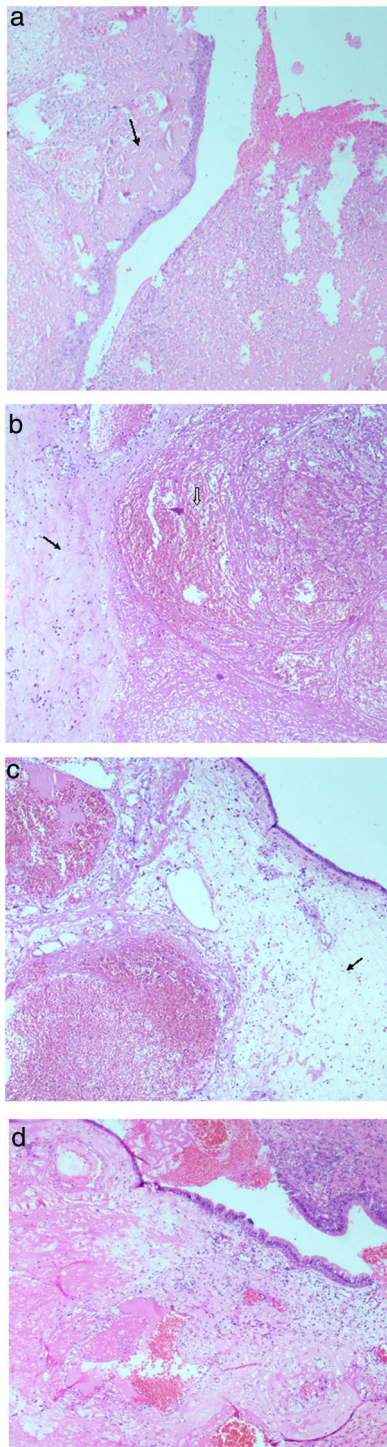

Figure 2 (a) Squamous metaplasia and ulceration replaced by acute inflammatory exudate, arrow pointing towards subepithelial fibrinous exudate (H&E stain at 40 $\times$). (b) An ectatic blood vessel with organising thrombus (arrow head) and arrow pointing towards adjacent area of stromal fibrosis (H&E stain at 40 $\times$). (c) Respiratory mucosa with marked subepithelial oedema (arrow) and ectatic blood vessels with thrombosis (H&E stain at 40 $\times$). (d) Polypoidal respiratory mucosa with subepithelial oedema, marked fibrin exudation and areas of recent haemorrhage (H&E stain at 40 $\times$).

necrosis, fibrosis and hyalinisation occur leading to a capsule formation around the haematoma, thus preventing its reabsorption. Later, neovascularisation develops within the capsule, where the new vessels are weak, and rebleeding might easily occur. Recurrent intracapsular bleeding, leads to the eventual formation of OH. Progressive expansion causes pressure demineralisation of adjacent bony sinus walls, leading to remodelling and subsequent bony erosion. Imayoshi et al.¹² have observed that vascular endothelial growth factor (VEGF) and its receptors (VEGFR2) are related to the neovascularisation seen in OH.

The radiological appearance of sinonasal OH is rather nonspecific. On CT scans without contrast the lesion is seen as a large mass causing expansion of the maxillary sinus with bony erosion and various degrees of heterogeneous high attenuation within the lesion. Post contrast, patchy heterogeneous enhancement is seen, probably due to the neovascularisation.⁷ The surrounding inflamed sinus mucosa in spite of the bony erosions points towards a benign process.⁹ On MRI scanning, the lesion is heterogeneous in signal intensity on both T1 and T2 weighted images and is always well demarcated from the surrounding structures. The heterogeneous signal intensity reflects the various components contained within the lesion, such as haemorrhage in various stages, fibrosis, and varying amounts of vascular proliferation. T2 weighted images demonstrate a hypointense peripheral rim which corresponds histologically with an attenuated fibrous pseudocapsule. This biphasic appearance is an important imaging characteristic of OH.⁴ Hur et al.¹³ have demonstrated irregular nodular, frond-like, papillary or cerebriform enhancement in all their cases.

OHs are diagnostic dilemmas clinically and radiographically, mimicking benign or malignant neoplastic processes. Various differential diagnoses to be considered for unilateral mass in the sinonasal cavity detected on CT and MR images include mucocoele, fungus ball, inflammatory polyp, cholesterol granuloma, inverted papilloma, haemangioma, and carcinoma. Contrast-enhanced CT or MRI scanning of the paranasal sinuses is extremely useful in excluding mucocoele, fungal ball, inflammatory polyp, and cholesterol granuloma as they do not usually enhance. Inverted papilloma primarily shows a characteristic convoluted cerebriform pattern on T2- or enhanced T1-weighted MR images. Clear cut bony destruction associated with adjacent tissue invasion is a hallmark of carcinoma. In contrast, OH typically shows thinning, expansion and smooth erosion of the sinus walls. The most difficult lesion to differentiate from OH both clinically and radiologically is sinonasal haemangioma, especially the cavernous type.

On histopathological examination OH cases show a combination of vascular ectasia, recent and old haemorrhage, oedema, fibrin exudation, fibrosis and hyalinisation and neovascularisation. Occasional cases may show some inflammatory granulation tissue in the subepithelial tissue. The primary histopathological differential diagnosis considered in the present series was haemangioma. Although dilated blood vessels and vascular proliferation which occur in haemangioma were seen in the cases studied, the presence of

abundant fibrin deposits with hyalinisation, haemorrhage and neovascularisation precluded the diagnosis. Surgical samples were processed in entirety to avoid missing any overt focus of atypia or malignancy. Fungal stains were done to exclude any invasive fungal sinusitis. Despite the presence of clinical and radiological features which bear a strong resemblance to malignancy, a negative histopathology result does not warrant further surgery. A high index of suspicion with careful histopathological examination is essential to arrive at the diagnosis.

The treatment of OH is complete surgical excision. Various approaches such as lateral rhinotomy, Caldwell-Luc, Denker's surgery, combined endoscopic and Caldwell-Luc approach and endoscopic sinus surgery have been described.^{1,4,5} Only 2 of our patients required a combined approach (Caldwell Luc plus endoscopic sinus surgery) to completely remove the disease. Most patients (80%) were managed by an endonasal endoscopic approach alone. We noted that we adopted a less invasive procedure with each subsequent case in our series and this could be attributed to increased awareness of the condition with time.

Conclusion

Sinonasal OH is a rare, benign, locally aggressive disease which mimics sinonasal malignancy both clinically and radiologically. Histopathology is confirmatory. Complete endonasal endoscopic surgical excision is sufficient in the majority of patients.

Ethical approval

Since this is a retrospective study, informed consent was not required. However, the institutional review board approval was obtained.

Conflicts of interest

The authors declare no conflicts of interest.

References

1. Yagisawa M, Ishitoya J, Tsukuda M. Hematoma-like mass of the maxillary sinus. *Acta Otolaryngol.* 2006;126:277–81.
2. Tabae A, Kacker A. Hematoma of the maxillary sinus presenting as a mass—a case report and review of literature. *Int J Pediatr Otorhinolaryngol.* 2002;65:153–7.
3. Ozhan S, Araç M, Isik S, Oznur II, Atilla S, Kemaloglu Y. Pseudotumor of the maxillary sinus in a patient with von Willebrand's disease. *Am J Roentgenol.* 1996;166:950–1.
4. Song HM, Jang YJ, Chung YS, Lee BJ. Organizing hematoma of the maxillary sinus. *Otolaryngol Head Neck Surg.* 2007;136:616–20.
5. Choi SJ, Seo ST, Rha KS, Kim YM. Sinonasal organized hematoma: clinical features of seventeen cases and a systematic review. *Laryngoscope.* 2015;125:2027–33.
6. Kim JS, Oh JS, Kwon SH. The increasing incidence of paranasal organizing hematoma: a 20 year experience of 23 cases at a single center. *Rhinology.* 2016;54:176–82.
7. Lee HK, Smoker WR, Lee BJ, Kim SJ, Cho KJ. Organized hematoma of the maxillary sinus: CT findings. *Am J Roentgenol.* 2007;88:W370–3.
8. Kim EY, Kim HJ, Chung SK, Dhong HJ, Kim HY, Yim YJ, et al. Sinonasal organized hematoma: CT and MR imaging findings. *Am J Neuroradiol.* 2008;29:1204–8.
9. Nishiguchi T, Nakamura A, Mochizuki K, Tokuhara Y, Yamane H, Inoue Y. Expansile organized maxillary sinus hematoma: MR and CT findings and review of literature. *Am J Neuroradiol.* 2007;28:1375–7.
10. Omura G, Watanabe K, Fujishiro Y, Ebihara Y, Nakao K, Asakage T. Organized hematoma in the paranasal sinus and nasal cavity: imaging diagnosis and pathological findings. *Auris Nasus Larynx.* 2010;37:173–7.
11. Ohta N, Watanabe T, Ito T, Kubota T, Suzuki Y, Ishida A, et al. Clinical and pathological characteristics of organized hematoma. *Int J Otolaryngol.* 2013;2013:1–6.
12. Imayoshi S, Kanazawa T, Fukushima N, Kikuchi H, Hasegawa M, Nagatomo T, et al. Three cases of organized hematoma of the maxillary sinus: clinical features and immunohistological studies for vascular endothelial growth factor and vascular endothelial growth factor receptor 2 expressions. *Case Rep Otolaryngol.* 2015;2015:32–846.
13. Hur J, Kim JK, Byun JS, Lee WJ. Imaging characteristics of sinonasal organized hematoma. *Acta Radiol.* 2015;56:955–9.